

EXHIBIT I

2005 Circulation article entitled,
“Transendocardial Autologous Bone Marrow Mononuclear
Cell Injection in Ischemic Heart Failure” by Dohmann et al.

BEST AVAILABLE COPY

Appl. Serial No. 10/064,000
Letter September 21, 2006

Access via PAY PER ARTICLE

Published online before print July 18, 2005, doi:10.1161/CIRCULATIONAHA.104.499173
(Circulation. 2005;112:521-526.)
© 2005 American Heart Association, Inc.

This Article

- ▶ [Abstract FREE](#)
- ▶ [Full Text \(PDF\)](#)
- ▶ [All Versions of this Article:](#)
[112/4/521 most recent](#)
[CIRCULATIONAHA.104.499173v1](#)
- ▶ [Alert me when this article is cited](#)
- ▶ [Alert me if a correction is posted](#)
- ▶ [Citation Map](#)

Heart Failure

Transendocardial Autologous Bone Marrow Mononuclear Cell Injection in Ischemic Heart Failure

Postmortem Anatomicopathologic and Immunohistochemical Findings

Hans F.R. Dohmann, MD*; Emerson C. Perin, MD, PhD*; Christina M. Takiya, MD, PhD; Guilherme V. Silva, MD; Suzana A. Silva, MD; Andre L.S. Sousa, MD; Claudio T. Mesquita, MD, PhD; Maria-Isabel D. Rossi, PhD; Bernardo M.O. Pascarelli, MD; Isabella M. Assis, MD; Helio S. Dutra, PhD; João A.R. Assad, MD; Rodrigo V. Castello-Branco, MD; Cantidio Drummond, MD; Hans J.F. Dohmann, MD, PhD; James T. Willerson, MD; Radovau Borojevic, PhD

From the Hospital Procardiaco (H.F.R.D., S.A.S., A.L.S.S., C.T.M., J.A.R.A., R.V.C.B., C.D., H.J.F.D.), Rio de Janeiro, Brazil; the Texas Heart Institute at St. Luke's Episcopal Hospital (E.C.P., G.V.S., J.T.W.), Houston, Tex; and the Institute of Biomedical Sciences and Clementino Fraga Filho Hospital, Federal University (C.M.T., M.-J.D.R., B.M.O.P., I.M.A., H.S.D., R.B.), Rio de Janeiro, Brazil.

Correspondence to Hans F.R. Dohmann, MD, Rua General Polidoro 192, 22080-000 Rio de Janeiro, Brazil (e-mail diretoria.cientifica@procardiaco.com.br), or Emerson C. Perin, MD, 6624 Fannin, Suite 2220, Houston TX 77030 (e-mail eperin@crescentb.net).

Received March 31, 2004; de novo received August 13, 2004; revision received January 28, 2005; accepted February 23, 2005.

Abstract

Background—Cell-based therapies for treatment of ischemic heart disease are currently under investigation. We previously reported the results of a phase I trial of transendocardial injection of autologous bone marrow mononuclear (ABMM) cells in patients with end-stage ischemic heart disease.

Services

- ▶ [Email this article to a friend](#)
- ▶ [Similar articles in this journal](#)
- ▶ [Similar articles in PubMed](#)
- ▶ [Alert me to new issues of the journal](#)
- ▶ [Download to citation manager](#)
- ▶ [Request Permissions](#)

PubMed

- ▶ [PubMed Citation](#)
- ▶ [Articles by Dohmann, H. F.R.](#)
- ▶ [Articles by Borojevic, R.](#)

Related Collections

- ▶ [Other myocardial biology](#)
- ▶ [Chronic ischemic heart disease](#)
- ▶ [Catheter-based coronary and valvular interventions: other](#)
- ▶ [Other Treatment](#)
- ▶ [Other Vascular biology](#)
- ▶ [Angiogenesis](#)
- ▶ [Heart failure - basic studies](#)
- ▶ [Ischemic biology - basic studies](#)

- ▲ Top
- Abstract
- ▼ Introduction
- ▼ Case Report

<http://circ.ahajournals.org/cgi/content/full/112/4/521>

7/26/05

The current report focuses on postmortem cardiac findings from one of the treated patients, who died 11 months after cell therapy.

▼ [Methods](#)
▼ [Results](#)
▼ [Discussion](#)
▼ [Conclusion](#)
▼ [References](#)

Methods and Results—Anatomicopathologic, morphometric, and immunocytochemical findings from the anterolateral ventricular wall (with cell therapy) were compared with findings from the interventricular septum (normal perfusion and no cell therapy) and from the inferoposterior ventricular wall (extensive scar tissue and no cell therapy). No signs of adverse events were found in the cell-injected areas. Capillary density was significantly higher ($P < 0.001$) in the anterolateral wall than in the previously infarcted tissue in the posterior wall. The prominent vasculature of the anterolateral wall was associated with hyperplasia of pericytes, mural cells, and adventitia. Some of these cells had acquired cytoskeletal elements and contractile proteins (troponin, sarcomeric α -actinin, actinin), as well as the morphology of cardiomyocytes, and appeared to have migrated toward adjacent bundles of cardiomyocytes.

Conclusions—Eleven months after treatment, morphological and immunocytochemical analysis of the sites of ABMM cell injection showed no abnormal cell growth or tissue lesions and suggested that an active process of angiogenesis was present in both the fibrotic cicatricial tissue and the adjacent cardiac muscle. Some of the pericytes had acquired the morphology of cardiomyocytes, suggesting long-term sequential regeneration of the cardiac vascular tree and muscle.

Key Words: angiogenesis • stem cells • heart failure • revascularization • ischemia

► Introduction

The role of cell-based therapy for the treatment of ischemic heart disease is currently under investigation. In view of the myocardium's limited capacity to regenerate spontaneously after an ischemic injury, the therapeutic use of exogenous progenitor cells has recently gained increasing interest. In vitro demonstration of functional cardiomyocyte differentiation from bone marrow-derived progenitor cells^{1,2} has prompted in vivo studies in animal models, and promising results have been obtained in the repair and regeneration of acute and chronic cardiac muscle lesions. Several types of progenitor cells have been used in experimental models, including bone marrow-derived endothelial and blood cell progenitors, as well as bone marrow mesenchymal progenitors.^{3–6}

▲ [Top](#)
▲ [Abstract](#)
• [Introduction](#)
• [Case Report](#)
▼ [Methods](#)
▼ [Results](#)
▼ [Discussion](#)
▼ [Conclusion](#)
▼ [References](#)

In humans, similar attempts have been made with surgical, intracoronary, or transendocardial introduction of bone marrow-derived cells to improve cardiac lesions.^{7,8} Our group recently reported the results of the first phase I human trial of transendocardial injection of autologous bone marrow mononuclear (ABMM) cells in patients with end-stage ischemic heart disease.⁹ We observed a significant increase in perfusion, contractility of ischemic myocardial segments, and functional capacity of the cell-injection recipients. This report presents postmortem cardiac findings from one of these patients.

► Case Report

The patient was a 55-year-old man with ischemic cardiomyopathy and 2 previous myocardial infarctions (in 1985 and 2000). He began to have symptoms of congestive heart failure 2 years before study enrollment. One year before enrollment, the patient had an ischemic stroke with mild residual right hemiparesis and resultant episodes of chronic tonic-clonic seizures. His risk factors for coronary artery disease included diabetes mellitus type II, hypertension, and hypercholesterolemia.

▲ [Top](#)
▲ [Abstract](#)
▲ [Introduction](#)
• [Case Report](#)
▼ [Methods](#)
▼ [Results](#)
▼ [Discussion](#)
▼ [Conclusion](#)
▼ [References](#)

The patient's functional capacity was evaluated at baseline by means of a ramp treadmill protocol¹⁰ with a peak maximal oxygen consumption ($\dot{V}O_{2\max}$) of $15.9 \text{ mL} \cdot \text{kg}^{-1} \cdot \text{min}^{-1}$ and a workload of 4.51 metabolic equivalents (METs). A baseline single-photon-emission computed tomography (SPECT) perfusion study showed a partially reversible perfusion defect in the anterolateral wall, a fixed perfusion defect (scar) in the inferior and posterior walls, and normal

perfusion in the septal wall.

Cardiac catheterization revealed a left ventricular ejection fraction of 11%, a 70% ostial and an 85% middle stenosis of the left anterior descending (LAD) coronary artery, an 80% proximal lesion of the left circumflex (LCx) coronary artery, and total occlusion of the first obtuse marginal artery and right coronary artery. The distal segments of the LAD and LCx were diffusely diseased. Owing to the severity and extent of the patient's coronary disease, he was not considered a candidate for surgical or interventional procedures. At enrollment in our study, he was in New York Heart Association (NYHA) functional class III and Canadian Cardiovascular Society (CCS) angina class III. His serum C-reactive protein level, complete blood count, creatine kinase level, and troponin level were normal at baseline.

The patient received a total of 3×10^7 ABMM cells (the [Table](#)) that had been harvested 2 hours before the procedure. With the guidance of electromechanical mapping,^{11,12} the cells were injected transendocardially into the anterolateral wall of the left ventricle. No periprocedural complications were observed.

View this table: **Phenotype and Functional Characterization of 3×10^7 Cells Injected via a Transendocardial Route***
[\[in this window\]](#)
[\[in a new window\]](#)

Noninvasive follow-up evaluation was performed 2 and 6 months after cell therapy. Invasive follow-up evaluation, with cardiac catheterization, was performed at 4 months and revealed no change in coronary anatomy. Symptomatic and functional improvements were noted because the patient returned to NYHA and CCS class I. Holter monitoring showed no malignant ventricular arrhythmias, and signal-averaged ECG parameters remained stable. There was no change in the patient's medications after cell therapy. There was no change in the global ejection fraction or left ventricular volume on echocardiography. The wall-motion index score (on 2-dimensional echocardiography) improved from 1.94 to 1.65 as contractility increased in 5 segments adjacent to the injected area. Myocardial perfusion, as assessed by SPECT, improved in the anterolateral wall. Mechanical data derived from SPECT showed improvements in regional ejection fraction, wall motion, and thickening. In addition, during ramp treadmill testing, the $\dot{V}O_2$ max increased from 15.8 to 25.2 mL \cdot kg⁻¹ \cdot min⁻¹, and the METs increased from 4.51 to 7.21 at 2 months. At 6-month follow-up testing, the $\dot{V}O_2$ max reached 31.6 mL \cdot kg⁻¹ \cdot min⁻¹, and the METs was 9.03.

From 6 to 11 months after the cell injection procedure, the patient's cardiovascular condition remained stable. At 11 months, however, he had a tonic-clonic seizure at home and was found in cardiopulmonary arrest by family members.

► Methods

After signed, informed consent was given by the family, an autopsy was performed, including morphological and immunocytochemical analysis of the heart. This report presents the anatomicopathologic findings about the infarcted areas of the anterolateral ventricular wall, which were the areas that had received bone marrow cell injections. The histological findings from this region were compared with findings from within the interventricular septum (which had normal perfusion in the central region and no cell therapy) and findings from the previously infarcted inferoposterior ventricular wall (which had extensive scarring and no cell therapy).

Immunocytochemical analysis of paraffin sections was performed with antibodies against factor VIII-related antigen (A0082, Dako), vimentin (M0725, Dako), smooth muscle α -actin (M0851, Dako), and CD34 and Ki-67 (NCL-L-End and NCL-Ki67MM1 respectively, Novocastra). Antibodies were reacted with Dako's EnVision+ System/HRP, with diaminobenzidine as a chromogen. Frozen sections were fixed, permeated with acetone, and incubated with antibodies for troponin T (T6277, Sigma), smooth muscle α -actin, sarcomeric actinin (A7811, Sigma), and desmin (D1033, Sigma). Antibodies were revealed

▲	Top
▲	Abstract
▲	Introduction
▲	Case Report
•	Methods
▼	Results
▼	Discussion
▼	Conclusion
▼	References

with anti-mouse or anti-rabbit IgG, F(ab)₂ fragment, conjugated to fluorescein isothiocyanate (1814192 and 1238833, respectively, Boehringer-Mannheim), and counterstained with a 0.1% solution of Evans blue dye (Merck).

Capillary density was monitored by using computerized image analysis (Image-Pro Plus, MediaCybernetics) of randomly selected fields in sections stained with hematoxylin and reacted with antibody for factor VIII-related antigen (n=108) and randomly selected fields in sections reacted with antibodies for smooth muscle α -actin (n=96). Transverse sections of capillaries identified by staining for factor VIII and pericyte-containing capillaries identified by staining for smooth muscle α -actin were quantified separately. Results were expressed as the mean number of capillaries per square millimeter in the case of factor VIII-stained slides or the number of capillaries containing pericytes in α -smooth-muscle-actin-stained slides. Larger vessels identified by a continuous wall of smooth muscle actin-positive mural cells were excluded. Differences between the anterolateral, septal, and posterior walls were assessed with Kruskal-Wallis ANOVA and the Student-Newman-Keuls method for pairwise multiple comparison. Results were considered significant if *P* was <0.05.

Evaluation of the capillary density inside the fibrotic areas within the cell-treated anterolateral wall versus the nontreated posterior wall was performed in 40 selected fields inside the fibrotic scars, excluding the regions containing cardiomyocytes. Microscope fields (at $\times 100$) of factor VIII-stained slides were digitized, and the number of transverse sections of capillaries per square millimeter of fibrotic zones was assessed. Differences between the treated infarcted zones and the nontreated fibrotic wall were assessed by the Mann-Whitney rank-sum test. Results were considered significant if *P* was <0.05.

► Results

Anatomopathologic Findings

The heart weighed 765 g. There was severe arteriosclerosis with subocclusive calcified atheromata in all coronary arteries, calcification of the pulmonary artery, and moderate atheromatosis of the aorta. The heart cavities were dilated, with hypertrophic walls. There was no evidence of any acute injury or of lesions that could be related to cell injections. A generalized, homogeneous endocardial opacification, affecting all the cardiac internal surfaces, was identified on histological examination as diffuse fibroelastic hyperplasia of the endocardium. Minute focal and punctate scars were observed, mainly in the posterior and anterolateral walls.

The apical zone was thinned and fibrotic. The posterior and apical regions had dense, fibrotic, well-circumscribed scars that separated cardiomyocyte bundles. The septal wall exhibited focal scars interspersed with cardiac fibers in the regions adjacent to the anterior and posterior ventricular walls, but it was devoid of fibrosis in the central region.

The anterolateral ventricular wall that received cell injections had elongated, irregular, and parallel reddish areas throughout. In the same wall, in adjacent regions that did not receive injections, the density and morphology of the fibrotic scars were similar to those of the posterior wall, suggesting that no overt differences were present among the different infarcted areas before cell injections.

Morphometric Analysis

The capillary density was significantly higher in the areas of the anterolateral ventricular walls that received cell injections than in the previously infarcted posterior wall (*P*<0.0001) (Figure 1A). The median capillary density in the anterolateral wall was apparently similar to that in the septal wall. However, the broad dispersion of the septal wall data, which may have been due to fibrotic areas in regions close or adjacent to the ventricular walls, generated a statistically significant difference between these 2 groups.

Figure 1. Number of capillaries per mm² in anterolateral, posterior, and septal walls of studied heart. A, Anti-factor VIII-associated antigen counterstained with hematoxylin. B, Anti-smooth muscle α -actin antigen

▲	Top
▲	Abstract
▲	Introduction
▲	Case Report
▲	Methods
•	Results
▼	Discussion
▼	Conclusion
▼	References



View larger version (12K):
[\[in this window\]](#)
[\[in a new window\]](#)

counterstained with hematoxylin. C, Capillaries reacted with anti-factor VIII-associated antigen inside fibrotic areas only in anterolateral and posterior walls. (n=108 microscope fields for A, 96 microscope fields for B; and 40 microscopic fields for C.) Differences were statistically significant among all groups in pairwise comparisons ($P<0.05$, Newman-Keuls method) for A and B. Differences were significantly different ($P<0.05$) between anterolateral and posterior walls in Mann-Whitney rank-sum test for C.

The density of capillaries that contained smooth muscle α -actin-positive cells within their walls was also assessed (Figure 1B). The number of such vessels was higher in the anterolateral wall than in the septal and posterior walls ($P<0.0001$). Larger vessels identified by a continuous wall of smooth muscle α -actin-positive mural cells were not included in these analyses. The capillary density was significantly higher within fibrotic areas of the anterolateral wall than within fibrotic areas of the posterior wall ($P<0.0001$) (Figure 1C).

Histological Findings

The anterolateral wall showed irregular, pale regions of fibrotic tissue intercalated with dark regions of cardiac muscle arranged in roughly parallel, interspersed bands, perpendicular to the ventricular wall plane (Figure 2A). No abnormal cell organization, growth, or differentiation or signs of previous focal necrosis, inflammatory reactions, or tissue repair were found in the region that had received cell injections. Inside the fibrotic tissue, trichrome and picrosirius collagen staining disclosed regions with decreased collagen density, in which a rich vascular tree was present. The anterolateral wall also showed larger central vessels that ramified into smaller ones, parallel to the cardiomyocyte bundles (Figure 2B). In the anterolateral wall, the peripheral zone of fibrotic areas merged into the cardiomyocyte layer and lacked well-defined limits, unlike the fibrotic areas observed in the posterior wall (Figure 2C). No fibrotic tissue was seen in the central area of the septal wall (Figure 2D).



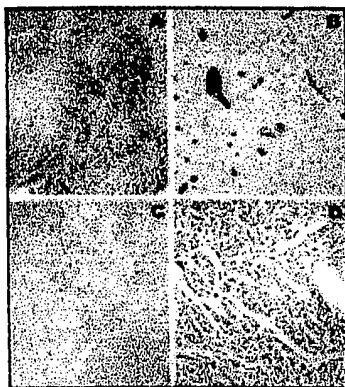

View larger version (163K):
[\[in this window\]](#)
[\[in a new window\]](#)

Figure 2. Gomori trichrome stain of anterolateral (A, B), posterior (C), and septal (D) walls. Increased vascular tree is present in B. Original magnification is $\times 40$ in A, B, and D; $\times 100$ in C.

Inflammatory cells were rare in the perivascular region: There were occasional isolated small groups of lymphocytes and, very rarely, granulocytes. At the interface between fibrotic tissue and cardiomyocyte bundles, 2 gradients merged: the decreasing blood vessel diameter and the increasing cardiomyocyte size. Very small cardiomyocytes were seen isolated in the fibrotic matrix adjacent to capillaries in the anterolateral wall, together with a progressively increasing number of fibroblastoid cells that were isolated or interspersed in small groups among the cardiomyocyte bundles.

Immunocytochemistry Findings

Immunocytochemical labeling of factor VIII-associated antigen identified a thin endothelial layer of blood vessels in the

posterior, septal (Figure 3A), and anterolateral (Figure 3B) ventricular walls. In the anterolateral wall, neither factor VIII nor CD34 was found in the fibroblastoid cell population inside the fibrotic matrix. In the posterior ventricular wall and septum, smooth muscle α -actin was readily identified in blood vessel wall cells. This protein was present both in pericytes and in the smooth muscle cells of the thin vessel wall layer (Figure 3C) in the anterolateral wall. The vascular tree of the anterolateral wall showed intense labeling in the blood vessel walls, which had a marked hypertrophy of smooth muscle cells (Figure 3D). The same staining pattern was present in isolated cells located in the perivascular position and in the adjacent region among cardiomyocytes and fibrotic matrix (Figure 3E). Vimentin was present in the endothelial layer of the anterolateral wall, in the perivascular cells, and in cells adjacent to or in close contact with the cardiomyocytes (Figure 4A). These cells frequently formed an extensive network that permeated the fibrotic matrix and the interstitial space among cardiomyocytes (Figure 4B).

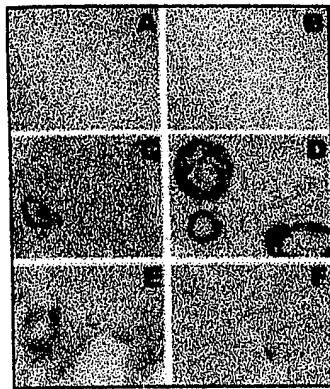

Figure 3. Immunocytochemical identification of factor VIII-associated antigen (A, B) and smooth muscle α -actin (C–E) in blood vessel walls of septal (A) and anterolateral (B–E) regions of studied heart, depicting increased vascular density (B) and hyperplasia of perivascular and mural cells (C–E). Ki67 reactivity was rarely present in perivascular cells of anterolateral wall (F). Original magnification x40 in A and B, x400 in C and D, and x1000 in E and F.

View larger version (121K):
[\[in this window\]](#)
[\[in a new window\]](#)

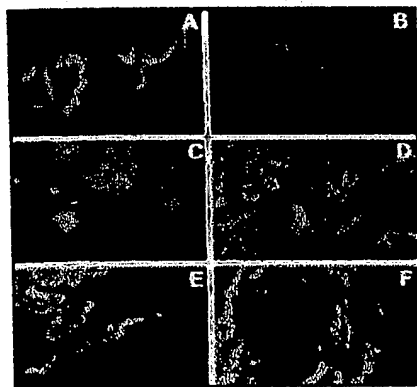

Figure 4. Anterolateral wall that received cell injection therapy. A and B, Immunostaining for vimentin depicted positive reaction in vascular wall and in fibroblastoid interstitial cells. C and D, Immunostaining for desmin showed small groups of intensely reactive cells between blood vessels and cardiomyocytes (C) and small cells inside cardiomyocyte bundles with typical striated cytoskeleton (D). E and F, Immunostaining for troponin showed positive reaction in all mural cells of medium-sized blood vessel. Original magnification is x1000 in A and F; x400 in B–E.

View larger version (92K):
[\[in this window\]](#)
[\[in a new window\]](#)

Desmin was identified in the same cell population. Desmin labeling was less intense in the vascular wall cells and isolated perivascular cells and was more intense in the cells adjacent to cardiomyocytes. On sections perpendicular to the main cardiomyocyte axis, thin desmin-positive fibrils were observed mainly in the submembrane region; on longitudinal sections, a typical transverse banded pattern of desmin was observed (Figure 4C and 4D). Among cardiomyocytes, some of the small cells had strong, peripheral desmin-stained areas (Figure 4D).

In vascular and perivascular cells in the posterior wall and septum, troponin labeling was negative. In the anterolateral wall, troponin labeling was negative in capillary walls but was positive in the adjacent pericapillary pericytes and in cells migrating into the pericapillary matrix (Figure 4E). In larger vessels, troponin-positive cells were observed in the outer cell layers and adventitia, occasionally forming a continuous troponin-positive cell layer around the vessel (Figure 4F). Isolated cells or small groups of troponin-positive cells were found in the area between the fibrotic tissue and cardiomyocytes and inside the adjacent cardiomyocyte bundles. The intensity of labeling increased in the proximity of cardiomyocytes, where some small fibroblastoid cells disclosed a bright cytoplasm homogeneously labeled for troponin (Figure 5A). Occasionally, such cells had an increased volume, with troponin labeling restricted to the periphery; the central area was filled by a troponin-negative cytoskeleton similar to the desmin-stained areas in small cardiomyocytes. In mature cardiomyocytes, troponin-specific antibody labeled the peripheral filamentous and sarcomeric cytoskeleton.

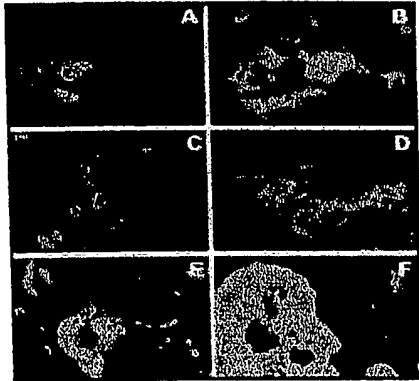

Figure 5. Anterolateral wall that received cell injection therapy. A, Immunostaining for troponin depicted small cardiomyocyte-like cells with intense reaction in peripheral cell area. B–F, Immunostaining for sarcomeric actinin depicted reactivity in mural cells of blood vessel (B–E) and isolated cells among cardiomyocytes with actinin organization similar to that of sarcomeres (E, F). Original magnification is x400 in A and F; x1000 in B–E.

View larger version (76K):

[\[in this window\]](#)

[\[in a new window\]](#)

Labeling of sarcomeric actinin was similar to that of troponin. However, both pericapillary pericytes and mural blood vessel cells in the anterolateral region were negative for sarcomeric actinin in blood vessels that were deeply embedded in the fibrotic scar matrix and that remained distant from cardiomyocyte bundles. The same cells located in vessels adjacent to or embedded between the cardiomyocyte bundles were positive for sarcomeric actinin, as were the isolated cells or small groups of fibroblastoid cells (Figures 5B and 5C). Some of these cells had increased in size and, in their central region, disclosed sarcomeric actinin that was already organized in the typical banded pattern of sarcomeres (Figures 5D and 5E). In this central region, isolated cells barely larger than pericytes could be observed; only a few sarcomeres were present, suggesting that those isolated cells had acquired some cardiomyocyte characteristics (Figure 5F).

The Ki67 antibody, which identifies cells actively engaged in replication, reacted only rarely with endothelial cells in the posterior wall. In the anterolateral region, the Ki67 antibody also reacted with pericapillary pericytes and with isolated fibroblastoid cells in the surrounding fibrotic matrix (Figure 3F). The overall cell reactivity with Ki67 antibody was relatively low.

► Discussion

Accumulating evidence from both experimental animal studies^{4–6} and human trials^{7–9} indicates that ABMM cell therapy improves myocardial perfusion in patients with ischemic heart disease. At the same time, clinical stem cell therapy research is focusing more on safety than on efficacy. The present report describes the postmortem study of one patient who underwent transendocardial injection of ABMM cells. Accordingly, the major findings in this report pertain to the procedure's safety: No abnormal or

- ▲ Top
- ▲ Abstract
- ▲ Introduction
- ▲ Case Report
- ▲ Methods
- ▲ Results
- Discussion

disorganized tissue growth, no abnormal vascular growth, and no enhanced inflammatory reactions were observed. In addition, some intriguing histological and immunohistochemical findings were documented: (1) There was a higher capillary density in the cell-treated area than in nontreated areas of the heart. (2) A proliferation of smooth muscle α -actin-positive pericytes and mural cells was noted. (3) The aforementioned cells expressed specific cardiomyocyte proteins.

▼ Conclusion
▼ References

In the postnatal period, new blood vessels form through either vasculogenesis or angiogenesis, in which proliferation of endothelial cells is followed by remodeling of the extracellular matrix and proliferation of blood wall cells.¹³⁻¹⁵ Endothelial cells can result from bone marrow-derived progenitors (postnatal vasculogenesis) or from the migration and proliferation of endothelial cells from existing vessels (angiogenesis).¹⁶ Mural cells such as pericytes and smooth muscle cells can be derived from bone marrow mesenchymal cells (stroma), myofibroblasts, and/or fibroblasts.¹⁷ In the neoangiogenic process, pericytes are derived either from cells of adjacent tissues (mobilized by growth factors produced by endothelial cells) or from proliferation of adventitial and pericapillary pericytes and their distal gliding on the abluminal side of the growing blood vessel's basement membranes.¹³ The alternative origination of pericytes from mesenchymal stem cells has been proposed and preliminarily confirmed in experimental models.¹⁸ Pericytes may be essential to achieve a physiological angiogenic process with resultant durable blood vessels. In the present case, when compared with the noninjected regions, the cell-injected wall had marked hyperplasia of pericytes and mural cells. The observed hypertrophic pericytes displayed 2 characteristics: First, although still located in the vascular wall, they expressed specific myocardial proteins and second, they were found in locations that suggested detachment, having migrated into the adjacent tissue and reached proximal cardiomyocytes that were either isolated or in small cell clumps. Closer to cardiomyocytes, the expression of myocardial proteins was enhanced, yielding brighter immunostaining throughout the whole cytoplasm. The significance of these findings remains to be established. However, within the posterior wall, none of the findings was seen, and small blood vessels could only rarely be found.

Notwithstanding the aforescribed data, the present report has limitations that severely restrict our ability to make conclusions about the role of ABMM cells in myocardial regeneration. The findings could have occurred by chance. It is impossible to exclude the influence of a natural recovery process as the cause for the difference in vascular density between cell-treated and nontreated areas. Comparisons of capillary density among different sections of wall were based on specimens from a single patient. Moreover, this is an isolated, uncontrolled case involving late events after injection of unlabeled cells; it precluded the use of any imaging technique that could have helped to colocalize and identify the presence of stem cell direct descendants within the vessel wall or myocardium. Therefore, the significant difference in vascular density between cell-treated and nontreated areas cannot be extrapolated to a larger population of similar patients. However, the increased vascular density within the cell-injected anterolateral wall accompanied that wall's improvement in perfusion as assessed by SPECT, whereas all other walls remained unchanged.

► Conclusion

At 11-month follow-up evaluation, stem cell therapy was not associated with any adverse histological findings. Morphological and immunohistochemical analysis of the area that underwent ABMM cell implantation suggested that that area had more capillaries than nontreated areas and that ABMM cell therapy was associated with hyperplasia of pericytes, mural cells, and adventitia. Some of these cells had acquired cytoskeletal elements and contractile proteins (desmin, troponin, and sarcomeric actinin).

▲ Top
▲ Abstract
▲ Introduction
▲ Case Report
▲ Methods
▲ Results
▲ Discussion
• Conclusion
▼ References

► Acknowledgments

The authors thank L. Maximilian Buja, MD, and Silvio Litovsky, MD, for reviewing the pathological findings; Marianne Mallia-Hughes, ELS, and Virginia Fairchild of the Section of Scientific Publications of the Texas Heart Institute, for editorial assistance; and William K. Vaughn, PhD, for assistance with statistical questions.

► Footnotes

*Drs Dohmann and Perin are coprincipal investigators. †

► References

1. Hakuno D, Fukuda K, Makino S, Konishi F, Tomita Y, Manabe T, Suzuki Y, Umezawa A, Ogawa S. Bone marrow-derived regenerated cardiomyocytes (CMG cells) express functional adrenergic and muscarinic receptors. *Circulation*. 2002; 105: 380–386. [[Abstract/Free Full Text](#)]
2. Makino S, Fukuda K, Miyoshi S, Konishi F, Kodama H, Pan J, Sano M, Takahashi T, Hori S, Abe H, Hata J, Umezawa A, Ogawa S. Cardiomyocytes can be generated from marrow stromal cells in vitro. *J Clin Invest*. 1999; 103: 697–705. [[Abstract/Free Full Text](#)]
3. Orlic D, Kajstura J, Chimenti S, Jakoniuk I, Anderson SM, Li B, Pickel J, McKay R, Nadal-Ginard B, Bodine DM, Leri A, Anversa P. Bone marrow cells regenerate infarcted myocardium. *Nature*. 2001; 410: 701–705. [[CrossRef](#)][[Medline](#)] [[Order article via Infotrieve](#)]
4. Jackson KA, Majka SM, Wang H, Pocius J, Hartley CJ, Majesky MW, Entman ML, Michael LH, Hirschi KK, Goodell MA. Regeneration of ischemic cardiac muscle and vascular endothelium by adult stem cells. *J Clin Invest*. 2001; 107: 1395–1402. [[Abstract/Free Full Text](#)]
5. Nishida M, Li TS, Hirata K, Yano M, Matsuzaki M, Hamano K. Improvement of cardiac function by bone marrow cell implantation in a rat hypoperfusion heart model. *Ann Thorac Surg*. 2003; 75: 768–773. [[Abstract/Free Full Text](#)]
6. Olivares EL, Ribeiro VP, João PS, Ribeiro KC, Mattos EC, Goldenberg RC, Mill JG, Dohmann HF, dos Santos RR, de Carvalho AC, Masuda MO. Bone marrow stromal cells improve cardiac performance in healed infarcted rat hearts. *Am J Physiol Heart Circ Physiol*. 2004; 287: H464–H470. [[Abstract/Free Full Text](#)]
7. Assmus B, Schächinger V, Teupe C, Britten M, Lehmann R, Dobert N, Grünwald F, Aicher A, Urbich C, Martin H, Hoelzer D, Dimmeler S, Zeiher AM. Transplantation of progenitor cells and regeneration enhancement in acute myocardial infarction (TOPCARE-AMI). *Circulation*. 2002; 106: 3009–3017. [[Abstract/Free Full Text](#)]
8. Strauer BE, Brehm M, Zeus T, Kostering M, Hernandez A, Sorg RV, Kogler G, Wernet P. Repair of infarcted myocardium by autologous intracoronary mononuclear bone marrow cell transplantation in humans. *Circulation*. 2002; 106: 1913–1918. [[Abstract/Free Full Text](#)]
9. Perin EC, Dohmann HFR, Borojevic R, Silva SA, Sousa AL, Mesquita CT, Rossi MI, Carvalho AC, Dutra HS, Dohmann HJ, Silva GV, Belem L, Vivacqua R, Rangel FO, Esporcate R, Geng YJ, Vaughn WK, Assad JA, Mesquita ET, Willerson JT. Transendocardial, autologous bone marrow cell transplantation for severe, chronic ischemic heart failure. *Circulation*. 2003; 107: 2294–2302. [[Abstract/Free Full Text](#)]
10. Gibbons R, Balady GJ, Bricker JT, Chaitman BR, Fletcher GF, Froelicher VF, Mark DB, McCallister BD, Mooss AN, O'Reilly MG, Winters WL, Gibbons RJ, Antman EM, Alpert JS, Faxon DP, Fuster V, Gregoratos G, Hiratzka LF, Jacobs AK, Russell RO, Smith SC; American College of Cardiology/American Heart Association Task Force on Practice Guidelines. Committee to Update the 1997 Exercise Testing Guidelines. ACC/AHA 2002 guideline update for exercise testing: summary article. A report of the American College of Cardiology/American Heart Association Task Force on Practice Guidelines (Committee to Update the 1997 Exercise Testing Guidelines). *J Am Coll Cardiol*. 2002; 40: 1531–1540. [[Free Full Text](#)]
11. Perin EC, Silva G, Sarmiento-Leite R, Sousa AL, Howell M, Muthupillai R, Lambert B, Vaughn WK, Flamm SD. Assessing myocardial viability and infarct transmural with left ventricular electromechanical mapping in patients with stable coronary artery disease: validation by delayed-enhancement magnetic resonance imaging. *Circulation*. 2002; 106: 957–961. [[Abstract/Free Full Text](#)]
12. Perin E, Silva GV, Sarmiento-Leite R. Left ventricular electromechanical mapping as a diagnostic method. In: Abela GS, ed. *Myocardial Revascularization: Novel Percutaneous Approaches*. New York, NY: Wiley-Liss; 2001: 183–195.
13. Jain RK. Molecular regulation of vessel maturation. *Nat Med*. 2003; 9: 685–693. [[CrossRef](#)][[Medline](#)] [[Order article via Infotrieve](#)]
14. Carmeliet P. Angiogenesis in health and disease. *Nat Med*. 2003; 9: 653–660. [[CrossRef](#)][[Medline](#)] [[Order article via Infotrieve](#)]
15. Carmeliet P. Mechanisms of angiogenesis and arteriogenesis. *Nat Med*. 2000; 6: 389–395. [[CrossRef](#)][[Medline](#)] [[Order article via Infotrieve](#)]
16. Isner JM, Asahara T. Angiogenesis and vasculogenesis as therapeutic strategies for postnatal neovascularization. *J Clin Invest*. 1999; 103: 1231–1236. [[Free Full Text](#)]
17. Oettgen P. Transcriptional regulation of vascular development. *Circ Res*. 2001; 89: 380–388. [[Abstract/Free Full Text](#)]
18. Ziegelhoeffer T, Fernandez B, Kostin S, Heil M, Voswinckel R, Helisch A, Schaper W. Bone marrow-derived cells do not incorporate into the adult growing vasculature. *Circ Res*. 2004; 94: 230–238. [[Abstract/Free Full Text](#)]

▲ Top
▲ Abstract
▲ Introduction
▲ Case Report
▲ Methods
▲ Results
▲ Discussion
▲ Conclusion
• References

This Article

- › [Abstract FREE](#)
- › [Full Text \(PDF\)](#)
- › [All Versions of this Article:](#)
[112/4/521 most recent](#)
[CIRCULATIONAHA.104.499178v1](#)
- › [Alert me when this article is cited](#)
- › [Alert me if a correction is posted](#)
- › [Citation Map](#)

Services

- › [Email this article to a friend](#)
- › [Similar articles in this journal](#)
- › [Similar articles in PubMed](#)
- › [Alert me to new issues of the journal](#)
- › [Download to citation manager](#)
- › [Request Permissions](#)

PubMed

- › [PubMed Citation](#)
- › [Articles by Dohmann, H. F.R.](#)
- › [Articles by Borojevic, B.](#)

Related Collections

- › [Other myocardial biology](#)
- › [Chronic Ischemic heart disease](#)
- › [Catheter-based coronary and valvular interventions: other](#)
- › [Other Treatment](#)
- › [Other Vascular biology](#)
- › [Angiogenesis](#)
- › [Heart failure - basic studies](#)
- › [Ischemic biology - basic studies](#)

HOME	HELP	FEEDBACK	SUBSCRIPTIONS	ARCHIVE	SEARCH	TABLE OF CONTENTS
CIRCULATION		ART, THRO, VASC BIO		ALL AHA JOURNALS		
CIRCULATION RESEARCH		HYPERTENSION		STROKE		

Circulation



[Return to article](#)

Phenotype and Functional Characterization of 3×10^7 Cells Injected via a Transendocardial Route*

Phenotype, % in ABMM cell fraction

CD45 ^{Lo} CD34 ⁺	3.2
CD45 ^{Lo} CD34 ⁺ HLA-DR ⁻	0.2
T cells (CD4 ⁺)	29.3
T cells (CD8 ⁺)	24.4
B cells (CD19 ⁺)	8.7
NK cells (CD56 ⁺)	0.7
Monocytes (CD14 ^{Hi})	13.7

Functional assay, cell No./ 10^6 ABMM cells

CFU-GM	802
CFU-F	1

NK indicates natural killer; CFU-F, colony-forming-unit fibroblasts; and CFU-GM, colony-forming-unit granulocyte/macrophages.

*After mononuclear fraction purification, cell viability was 98.1%.

[Return to article](#)

Circulation

citeTrack

Let the article find you!

PowerPoint Slide

► [Help viewing high resolution images](#)
► [Return to article](#)

(Downloading may take up to 30 seconds.
If the slide opens in your browser, select File -> Save As to save it.)
Click on image to view larger version.

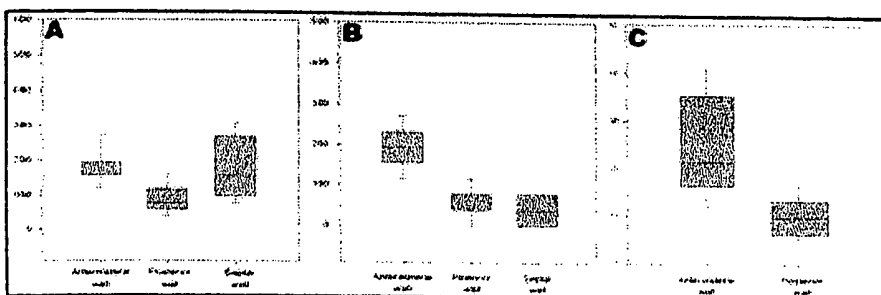

Figure 1. Number of capillaries per mm² in anterolateral, posterior, and septal walls of studied heart. A, Anti-factor VIII-associated antigen counterstained with hematoxylin. B, Anti-smooth muscle α -actin antigen counterstained with hematoxylin. C, Capillaries reacted with anti-factor VIII-associated antigen inside fibrotic areas only in anterolateral and posterior walls. (n=108 microscope fields for A; 96 microscope fields for B; and 40 microscopic fields for C.) Differences were statistically significant among all groups in pairwise comparisons ($P<0.05$, Newman-Keuls method) for A and B. Differences were significantly different ($P<0.05$) between anterolateral and posterior walls in Mann-Whitney rank-sum test for C.

► [Return to article](#)

Circulation

citeTrack

Let the article find you!

PowerPoint Slide

► Help viewing high resolution images

► Return to article

(Downloading may take up to 30 seconds.

If the slide opens in your browser, select File -> Save As to save it.)

Click on image to view larger version.

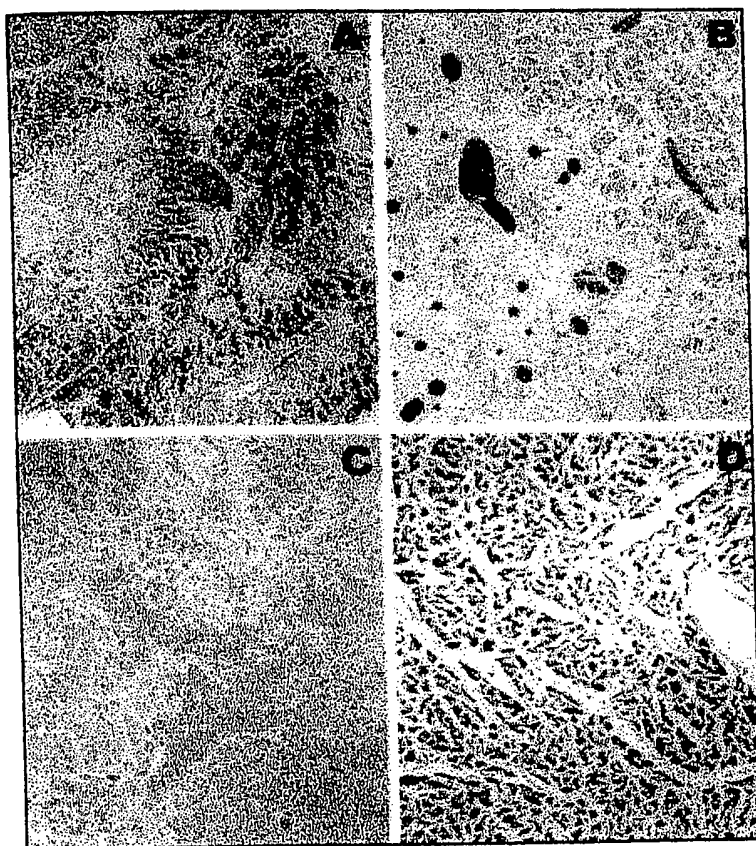

Figure 2. Gomori trichrome stain of anterolateral (A, B), posterior (C), and septal (D) walls. Increased vascular tree is present in B. Original magnification is x40 in A, B, and D; x100 in C.

Circulation



PowerPoint Slide

- ▶ [Help viewing high resolution images](#)
- ▶ [Return to article](#)

(Downloading may take up to 30 seconds.
If the slide opens in your browser, select File -> Save As to save it.)
Click on image to view larger version.

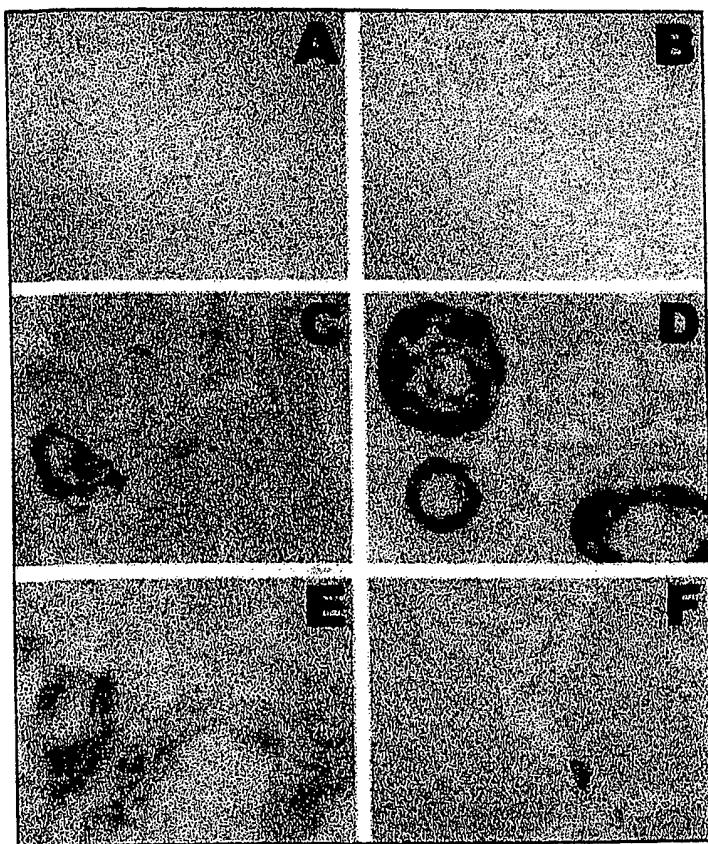

Figure 3. Immunocytochemical identification of factor VIII-associated antigen (A, B) and smooth muscle α -actin (C-E) in blood vessel walls of septal (A) and anterolateral (B-E) regions of studied heart, depicting increased vascular density (B) and hyperplasia of perivascular and mural cells (C-E). Ki67 reactivity was rarely present in perivascular cells of anterolateral wall (F). Original magnification $\times 40$ in A and B, $\times 400$ in C and D, and $\times 1000$ in E and F.

Circulation

citeTrack

Let the article find you!

PowerPoint Slide

› [Help viewing high resolution images](#)
› [Return to article](#)

(Downloading may take up to 30 seconds.
If the slide opens in your browser, select File -> Save As to save it.)
Click on image to view larger version.

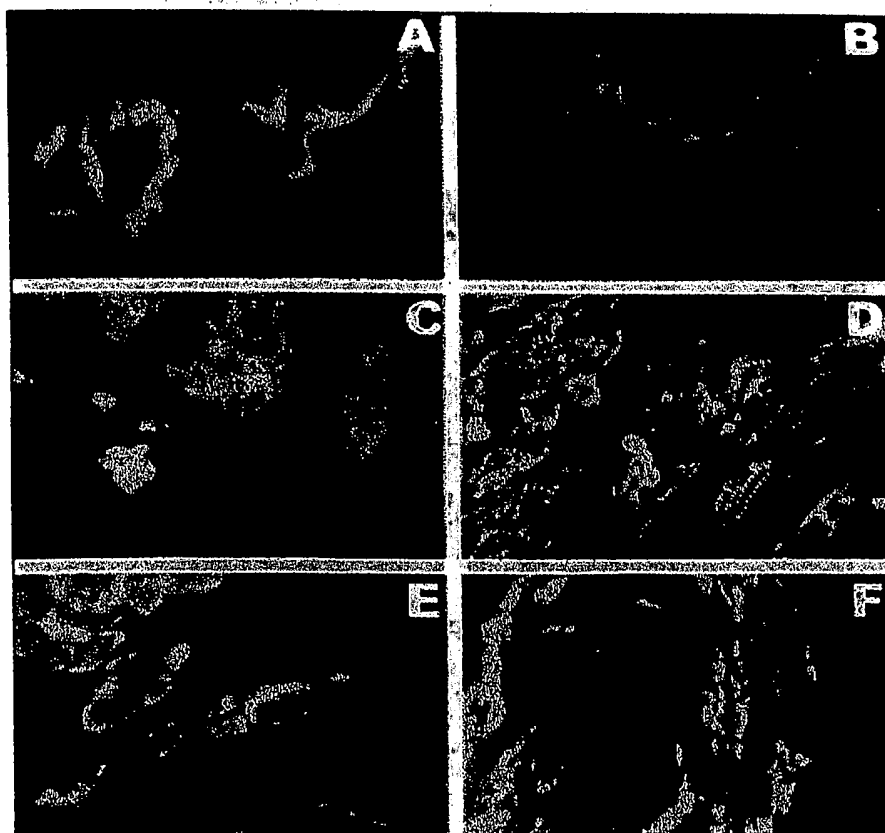

Figure 4. Anterolateral wall that received cell injection therapy. A and B, Immunostaining for vimentin depicted positive reaction in vascular wall and in fibroblastoid interstitial cells. C and D, Immunostaining for desmin showed small groups of intensely reactive cells between blood vessels and cardiomyocytes (C) and small cells inside cardiomyocyte bundles with typical striated cytoskeleton (D). E and F, Immunostaining for troponin showed positive reaction in all mural cells of medium-sized blood vessel. Original magnification is $\times 1000$ in A and F; $\times 400$ in B–E.

**This Page is Inserted by IFW Indexing and Scanning
Operations and is not part of the Official Record**

BEST AVAILABLE IMAGES

Defective images within this document are accurate representations of the original documents submitted by the applicant.

Defects in the images include but are not limited to the items checked:

- ☒ **BLACK BORDERS**
- ☐ **IMAGE CUT OFF AT TOP, BOTTOM OR SIDES**
- ☒ **FADED TEXT OR DRAWING**
- ☐ **BLURRED OR ILLEGIBLE TEXT OR DRAWING**
- ☐ **SKEWED/SLANTED IMAGES**
- ☐ **COLOR OR BLACK AND WHITE PHOTOGRAPHS**
- ☐ **GRAY SCALE DOCUMENTS**
- ☐ **LINES OR MARKS ON ORIGINAL DOCUMENT**
- ☐ **REFERENCE(S) OR EXHIBIT(S) SUBMITTED ARE POOR QUALITY**
- ☐ **OTHER:** _____

IMAGES ARE BEST AVAILABLE COPY.

As rescanning these documents will not correct the image problems checked, please do not report these problems to the IFW Image Problem Mailbox.